Ultrasound – Abdominal Wall Evaluation

PURPOSE:

To evaluate abdominal wall for muscular and soft tissue abnormalities, including hernias, soft tissue masses, fluid collections, and other focal or palpable abnormalities.

ORDERABLES:

US ABDOMINAL WALL OR LOWER BACK SOFT TISSUES

SCOPE:

Applies to all ultrasound studies performed for the evaluation of abdominal or inguinal hernias in:

- UT Southwestern University Hospitals and Clinics, Imaging Services (UTSW)
- Parkland Health and Hospital System, Department of Radiology (PHHS)

INDICATIONS:

- Signs (example: mass) or symptoms (examples: pain, fullness) associated with hernia
- Abnormal findings on other imaging studies
- Follow up known hernia

CONTRAINDICATIONS:

• No absolute contraindications

EQUIPMENT:

- Linear array transducers with a frequency range of 10-12 MHz and large field of view (5 cm).
- Linear, sector, or curvilinear transducers with a frequency range of 2-9 MHz may be required for appropriate penetration and resolution depending on patient's body habitus.

PATIENT PREPARATION:

None

EXAMINATION:

GENERAL GUIDELINES:

A complete examination includes evaluation of the region corresponding to the patient's signs or symptoms.

EXAM INITIATION:

- Introduce yourself to the patient/family
- Verify patient identity using patient name and DOB
- Explain test
- Obtain patient history including symptoms. Enter and store data page
- Place patient in supine and/or standing position

TECHNICAL CONSIDERATIONS:

- Review any prior imaging, making note of associated abnormalities requiring evaluation.
- Images should be taken with and without Valsalva maneuver, with proper annotation.
- Images should be taken supine and standing, with proper annotation.
- Hernias:
 - Hernia sac and hernia neck should be documented with size measurements.

- Contents of the hernia sac (bowel, fluid, etc) should be evaluated. For instance, detection of bowel gas and peristalsis indicate a bowel-containing hernia.
- Evaluated for reducibility, tenderness, and change in overlying skin color (erythema).
- Fat/omental herniation may appear indistinct from the surrounding subcutaneous fat.
 Higher frequency transducer and movement of fat during Valsalva can help discern the two.
- Anterior abdominal wall hernias typically occur at midline, around the periumbilical region, and along the lateral margin of the rectus abdominis muscle, the oblique muscle superolaterally, and the IEA inferomedially. See Appendix
- Rectus Diastasis
 - Rectus diastasis is the widening of the space between the two rectus muscles of the anterior abdominal wall
 - Leads to stretching and thinning of the central fibrous band (linea alba)
 - Superimposed abdominal wall laxity may lead to outward bulging (eventration) without hernia (no peritoneal defect or hernia sac)
- Focal Abnormalities:
 - Use of color, Power and microDoppler techniques help distinguish vascular from non-vascular tissue
 - Focal abnormalities should be measured in three planes, preferably in dual-screen
 - Panoramic images help document abnormalities larger than the transducer's field-ofview

DOCUMENTATION:

Focal Abnormalities

- Grayscale images
 - Longitudinal images:
 - Representative images of the palpable or sonographic abnormality
 - Measurements included if abnormal
 - Transverse images:
 - Representative images of the palpable or sonographic abnormality
 - Measurements included if abnormal
 - Cine images:
 - Cine sweep, transverse (superior to inferior) and long of entire region (use trapezoid/wide view if needed)
 - Dynamic images during Valsalva with annotations
 - Without and with color, power, and microDoppler

Assessment for rectus diastasis

- Requires panoramas across abdominal wall, sequentially from sub-xyphoid to pubis, every 2 cm or so
- Measuring distance between rectus muscles (the linea alba... if > 1-2 cm, this is rectus diastasis)
- If there is outward outpouching of the linea alba, this is called eventration (not strictly hernia, unless there is a superimposed peritoneal defect)
- Evaluate area(s) of greatest separation without and with Valsalva, with annotations

Assessment of abdominal wall hernias

- Longitudinal and Transverse images:
 - Representative images of the palpable or sonographic abnormality

- Measurement of sac
- Without/with Valsalva
- o Measurement of neck of peritoneal defect at widest dimensions
- Note if hernia is sub-umbilical (immediate deep to), or peri-umbilical (above, below, or off to the side)
- Document peristalsis
- Cine loops
 - With Valsalva and relaxation, with annotations
 - Of mobile debris, if present
 - Of peristalsis, if seen
- Panoramic images if hernia does not fit within a single field-of-view

PROCESSING:

- Review examination images and data
- Export all images to PACS
- Document relevant history and any study limitations

REFERENCES:

ACR-AIUM Practice Guideline (Revised 2007)

Stavros AT et al. Dynamic Ultrasound of Hernias of the Groin and Anterior Abdominal Wall. Ultrasound Quarterly 2010;26:135-169.

- <u>https://pubs.rsna.org/doi/10.1148/rg.2020190170?url_ver=Z39.88-</u> 2003&rfr_id=ori:rid:crossref.org&rfr_dat=cr_pub%20%200pubmed
- https://www.clinicalradiologyonline.net/article/S0009-9260(12)00242-5/fulltext
- https://www.ncbi.nlm.nih.gov/pmc/articles/PMC7441131/
- https://link.springer.com/article/10.1007/s10029-021-02463-z

APPENDIX:

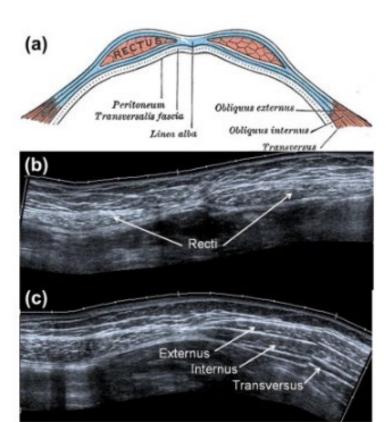

<u>Rectus Diastasis</u>

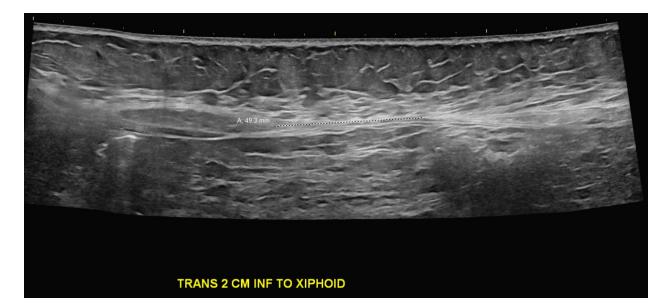

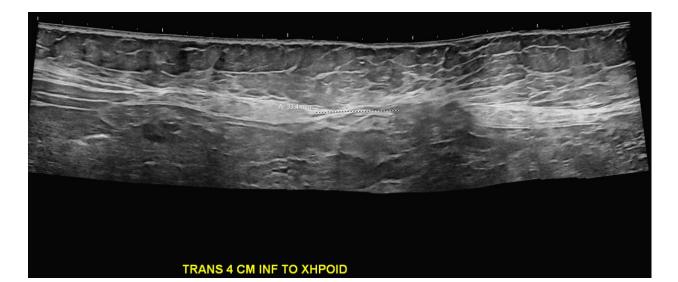

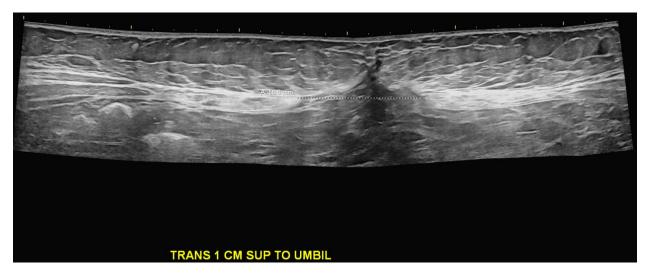

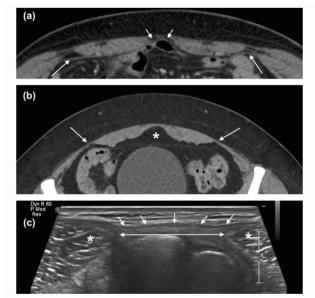

Normal anatomy of the anterior abdominal wall on CT above the level of the arcuate line (**a**), with clear depiction of the anterior component of the rectus sheath from the external oblique, the posterior component from the transversus abdominis (long arrow), and the internal oblique aponeurosis contributing to both the anterior and posterior sheath. Note the medial fat deposition of the rectus muscles close to the linea alba, which is a normal variant (short arrows). The corresponding CT below the level of the arcuate line (**b**) shows the lateral strap muscle aponeurosis anterior to the rectus muscle bellies (long arrows) and only the transversalis fascia and peritoneal lining forming the posterior sheath, with preperitoneal fat (asterisk) between the two. On ultrasound (**c**), diastasis recti in a 35 year old primiparous woman is well depicted, with the linea alba forming a well-defined low echo structure (short arrows) between the rectus muscle bellies (asterisks). The inter-rectus distance (IRD) is shown by the double-headed arrow

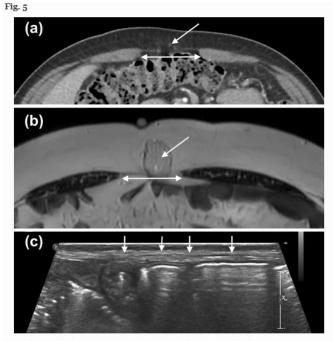

CT (a) and MR (b) clearly depict co-existent herniation of pre-peritoneal fat (arrows) in conjunction with rectus diastasis (double headed arrows). Where there is a clear linea alba defect and fat protrusion, the diagnosis is straightforward. Conversely, where the linea alba is simply markedly attenuated and "threadbare" (ultrasound image, c; compare with the normal linea alba in Fig. 2c) it may be challenging to determine if the small defects (arrows in 5c) denote true hernias of preperitoneal fat or not

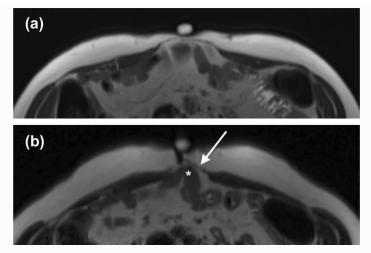

Straining MR performed at rest (**a**) and during attempted transversus abdominis muscle engagement exercise (**b**) shows a considerable reduction in IRD with muscle contraction, and corresponding corrugation of the linea alba (arrow in 3b). There is minor anterior protrusion of a bowel loop (asterisk in 3b) without herniation. The small high signal nodule above the skin surface is a cod liver oil capsule that has been taped to the patient to mark the area of interest

UT Southwestern Department of Radiology

<u>Hernia</u>

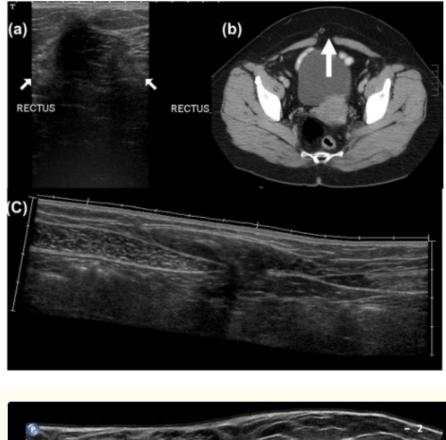

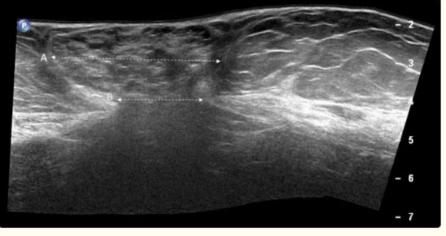

Fig. 6

Umbilical hernia. Ultrasonography shows omental fat (A: caliper) through a defect (B: caliper) in the linea alba

UT Southwestern Department of Radiology

SPIGELIAN HERNIAS: Anterior abdominal wall hernia that occurs along the lateral margin of the rectus abdominis muscle, the oblique muscle superolateraly, and the IEA inferomedially.

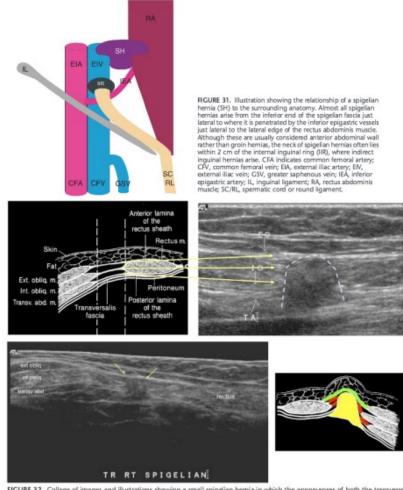

FIGURE 32. Collage of images and illustrations showing a small spigelian hemia in which the aponeuroses of both the transverse abdominis (TA) and the internal oblique (IO) muscles are torn, but in which the external oblique (EO) aponeurosis, as usual, is intact. This is the most common pattern of aponeurosis defects in spigelian hemias. Drawing adapted from Skandalakis.

PROCESSING:

- Review examination images and data
- Export all images to PACS
- Document relevant history and any study limitations

REFERENCES:

- ACR-AIUM Practice Guideline (Revised 2007)
- Stavros AT et al. Dynamic Ultrasound of Hernias of the Groin and Anterior Abdominal Wall.
- Ultrasound Quarterly 2010;26:135-169.

CHANGE HISTORY:

STATUS	NAME & TITLE	DATE	BRIEF SUMMARY
Submission	Alyssa Harmon	10/10/2022	Submitted
Approval			Approved
Review			Reviewed
Revisions			